



FOCUS ON  
**HEALTH**

## **Radiography and Clinical Technology**

**Self-study CPD activity**

**Activity Reference Number:**

**A6(25) 2028**

**Topic**

Respiratory System in Chest Imaging

**Article(s)**

Aging-Related Findings of the Respiratory System in Chest Imaging: Pearls and Pitfalls

**Speciality**

Diagnostic  
General

**Profession(s)**

Radiographer  
Radiologist

***You can complete any one, or all the parts of this activity***

Part 1 is approved for **TWO (2) Clinical** Continuing Education Units (CEU's)

Part 2 is approved for **TWO (2) Clinical** Continuing Education Units (CEU's)



# Aging-Related Findings of the Respiratory System in Chest Imaging: Pearls and Pitfalls

Elisa Baratella<sup>1</sup> · Ilaria Fiorese<sup>1</sup> · Pierluca Minelli<sup>1</sup> · Alberto Veiluva<sup>1</sup> · Cristina Marrocchio<sup>1</sup> · Barbara Ruaro<sup>2</sup> · Maria Assunta Cova<sup>1</sup>

Accepted: 19 October 2022 / Published online: 1 December 2022

© The Author(s), under exclusive licence to Springer Science+Business Media, LLC, part of Springer Nature 2022

## Abstract

**Purpose of Review** The purpose of this review is to describe the main features of the aging chest, studied through different imaging modalities.

**Recent Findings** Aging-related changes of the respiratory system are inevitable. Therefore, it is mandatory to be familiar with the para-physiological changes that occurs, in order to avoid inappropriate interpretation of radiological findings that put patients at risk of over or undertreatment.

**Summary** The role of the radiologist is fundamental in evaluating aging-related processes affecting the respiratory system and in distinguishing them from frank diseases.

**Keywords** Aging chest · Chest CT · Chest X-ray · Digital tomosynthesis · Artificial intelligence

## Abbreviations

CXR	Chest X-ray
CT	Computed tomography
CAD	Computer-aided diagnosis
COPD	Chronic obstructive pulmonary disease
HU	Hounsfield unit
AI	Artificial intelligence

DTS	Digital tomosynthesis
ILA	Interstitial lung abnormalities
TB	Tuberculosis

## Introduction

Population is aging, with a global life expectancy of around 77.2 years in 2050, as reported by the United Nation Department of Economic and Social Affairs. It is estimated that in 2030 the percentage of population aged 65 years will reach 22% in Europe and Northern America, 19% in Australia/New Zealand, and 16% in Eastern and Southern Asia [1].

Conventionally, an individual older than 65 years of age is defined an elderly [2]. Physiologically, aging involves functional processes and anatomical structures and it is well known that there is a wide spectrum of CT findings that do not represent relevant diseases in elderly asymptomatic patients [3]; however, differentiating between para-physiological changes and pathological features can be particularly challenging in the elderly.

Therefore, knowing aging-related changes is mandatory for a correct interpretation of the images.

In this review, the main para-physiological changes in the geriatric population will be discussed, with a focus on the possible application of Artificial Intelligence (AI) in this specific area of interest (Fig. 1).

---

This article is part of the Topical collection on *Geriatrics*.

---

✉ Elisa Baratella  
elisa.baratella@gmail.com

<sup>1</sup> Department of Radiology, Cattinara Hospital, University of Trieste, 34127 Trieste, Italy

<sup>2</sup> Department of Pulmonology, Cattinara Hospital, University of Trieste, 34127 Trieste, Italy

## Main Text

### Morphologic Changes of Chest Wall and Thoracic Muscles

In elderly patients, thorax morphological changes are frequent and need to be known, in order to avoid improper images interpretation. These changes involve the chest wall, thoracic spine, diaphragm, and muscles, with costal cartilage calcification and muscle mass loss representing the most common findings [4]. The chest wall changes in shape and dimension, with an increase of its diameter in the sagittal view and a reduction in the lateral view (Fig. 2A, B).

Asymmetry of the lungs may be subsequent to the elevation of the hemidiaphragm, frequently observed after cardiothoracic surgery related to a iatrogenic lesion of the phrenic nerve, or to the lowering of the left hemidiaphragm due to the increase in the heart volume [5]. Moreover, an elevation of the right diaphragm is commonly seen in elderly, an alteration that can be related to the anatomical relationship between the lung and the liver (Fig. 3A, B).

Typing of the diaphragm, typically caused by chronic obstructive pulmonary disease, is a frequent imaging finding in the older adult (Fig. 3C). Large hiatal hernia occurs more frequently in older age, particularly in females, due to the weakened or torn phrenoesophageal membrane [6].

Chondro-sternal ossifications frequently occur in elderly, typically centrally distributed in female and peripheric in male. (Fig. 4).

The so-called “senile osteoporosis” is an age-related process not associated with other diseases, more commonly seen in women. Osteoporosis may lead to a height reduction and deformation of vertebral bodies, resulting in an increase of the kyphosis and in a shortening of the spine. A bridging osteophyte in spondylodiscoarthrosis, costal arthrosic hypertrophy, and bony island can simulate parenchymal opacities on Chest X-ray (CXR), representing the most common cause of doubtful nodular lesion. In these cases, the use of Digital Tomosynthesis (DTS) could be useful to solve the problem.

Aging determines gradual and inevitable changes of functional and structural features of the musculoskeletal system that leads to a loss of volume, leading to a diffuse decrease in attenuation on the CXR of the elderly patient, consequent to the reduced attenuation of fat tissue against muscles, thus simulating emphysema [4]. In addition, along with the structural musculoskeletal changes, a decrease in contractility and elasticity of muscles occurs.

This is physiologically due to the reduction of water content, as well as the increase of connective tissue and lipids. These processes, although their extreme individual variability, depending on genetic, environmental, and lifestyle factors, are significantly reduced in subjects who perform constant physical activity [7]. Several studies have proved the link between sarcopenia and chronic obstructive pulmonary disease (COPD): above all, a systematic review and meta-analysis by Benz et al. showed that the overall presence of sarcopenia in patients with COPD was 21.6%, with a peak of 63% of COPD patients residing in nursing homes [••<sup>8</sup>]. The combination of sarcopenia and frailty with factors such as impairment of respiratory functions and

**Fig. 1** Main alterations of thoracic structures in the geriatric population



**Fig. 2** Chest X-ray in postero-anterior (A) and lateral projection (B) shows typical chest wall morphologic changes in shape and dimension: a reduction in the lateral diameter and an increase in the sagittal diameter. On the lateral view a shortening of the thoracic spine is evident, along with the deformation of vertebral bodies and increasing of dorsal kyphosis



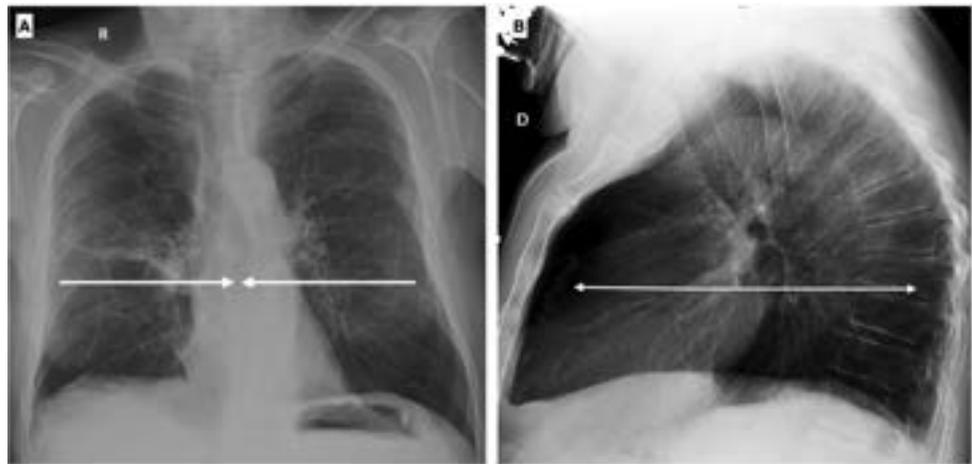

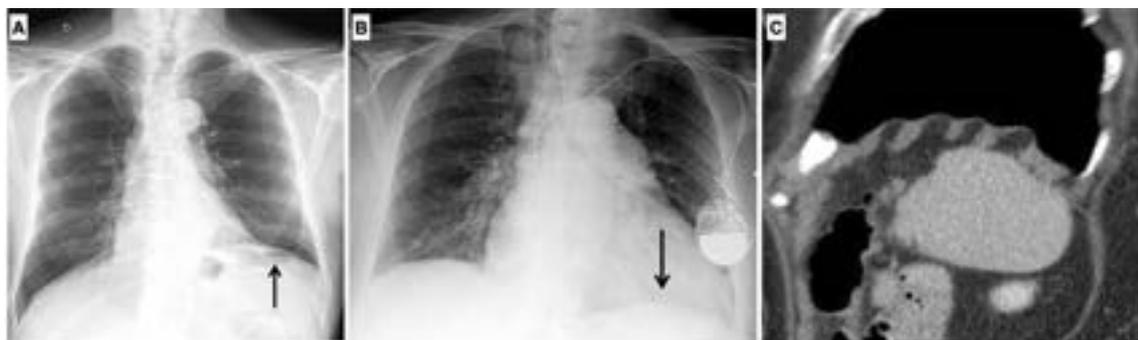

**Fig. 3** On chest X-ray of the elderly, a common finding is the elevation of the left hemidiaphragm related to cardiothoracic surgery (A); on the contrary a lowering of the left hemidiaphragm due to increasing heart volume can be frequently seen as well (B). On

sagittal MPR reconstruction, typings of the diaphragm caused by chronic obstructive pulmonary disease should not be misinterpreted as pathological findings (C)

**Fig. 4** Three-dimensional images of thoracic wall show chondro-sternal ossification, typically located centrally in females (A) and peripherally in males (B)



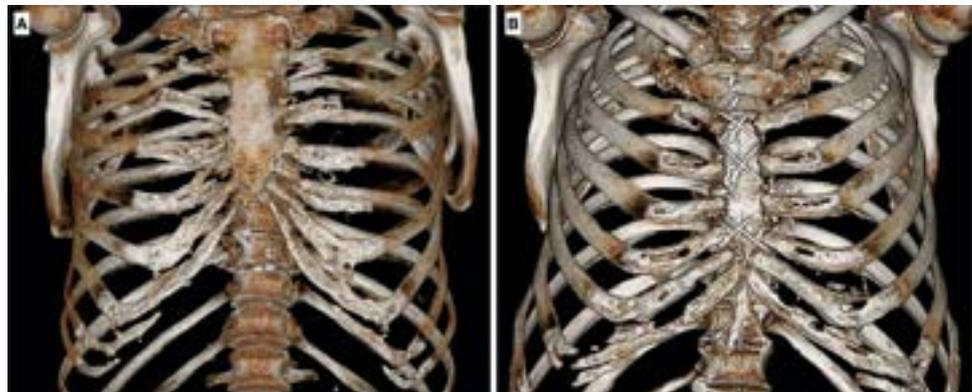

inactivity are associated with the poorest clinical outcomes [9, 10]. There is a proved vicious circle between sarcopenia and COVID-19: patients with sarcopenia are expected to have increased infection rates and worsen prognoses, as well as COVID-19 itself tends to aggravate sarcopenia because of systemic inflammation and lack of exercise.

The assessment of thoracic muscles may be performed with different imaging methods: in case of sarcopenia, lung

ultrasound shows thinning of pectoral muscles, with decreased echogenicity and upheaval of the typical fibrillar appearance [11]. Chest CT allows Hounsfield Unit (HU) average calculation for the evaluation of myosteatosis and measurement of area and perimeter of paraspinial and pectoral muscles [12] (Fig. 5). MRI is superior for the assessment of intramuscular fat because of its better contrast between muscles and fatty tissue [13].



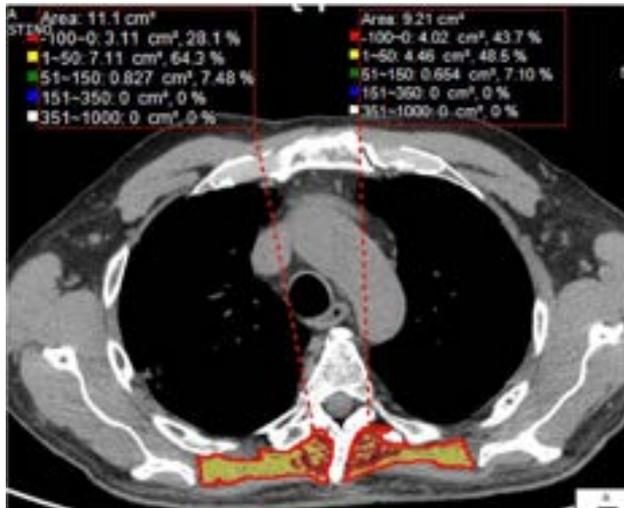

**Fig. 5** Using commercial software, it is possible to quantify the volume and the density of paraspinal muscles, commonly atrophic in elderly patients

### Morphological Changes of the Airways

There is a lack of studies in literature regarding the normal radiological appearance of airways in the elderly [14].

One of the most frequent changes affecting the airways is represented by tracheobronchial cartilage calcifications, which are found in about 40–65% of people aged 60–79 years (Fig. 6). The displacement of the trachea on the right side can be frequently observed, due to the enlargement of the aortic arch.

Trachea is typically characterized by oval or round shape, non-calcified, with a diameter of 25–27 mm in men and 21–23 mm in women. A tracheal deformity, the so-called “saber-sheath” trachea, is a common finding in the elderly and is considered a pathognomonic sign of COPD (chronic obstructive pulmonary disease), a feature occurring mostly in men (Fig. 7).

**Fig. 6** Chest X-ray of a 74-year-old female shows diffuse tracheobronchial calcifications (A), better visualized on coronal MPR reconstruction (B)

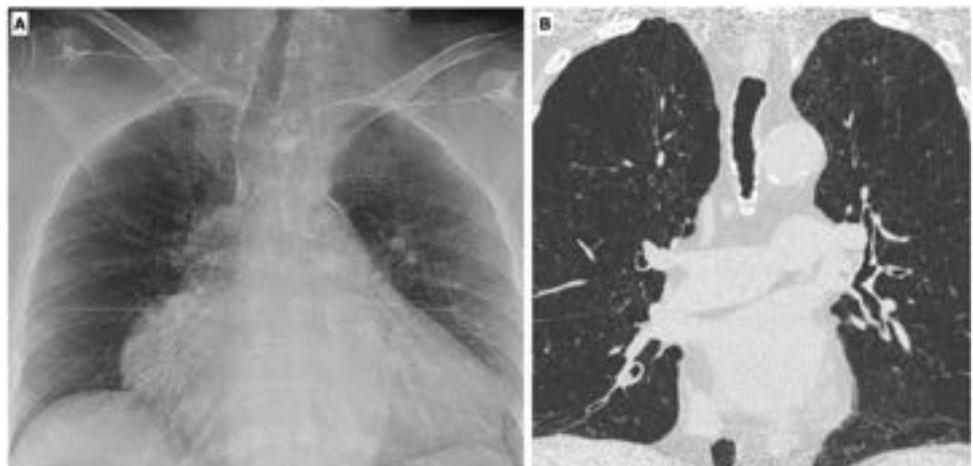

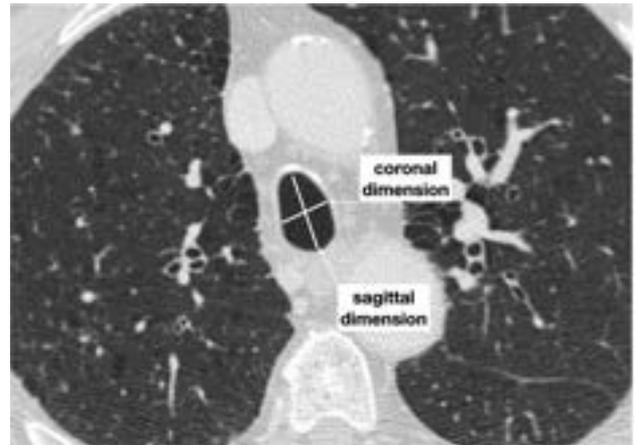

**Fig. 7** Axial high-resolution CT image in inspiratory phase of a 78-year-old male with a severe COPD shows a saber-sheath trachea characterized by a reduction in coronal diameter with an increase in sagittal diameter (tracheal index < 0.67). Moreover, ossification of tracheal ring can be noticed

On CT scan it is possible to detect airway structure alterations, such as bronchial wall thickening and bronchial dilatation [15], whose degree correlates with lung function [16]. In asymptomatic elderly, bronchial dilatation and bronchial wall thickening related to collagen deposition are frequently seen [3] (Fig. 8). Even if Matsuoka et al. reported a significant relationship between bronchoarterial ratio and aging [17], it is still not clear how to interpret these radiological findings; therefore, particular attention should be paid in diagnosing bronchiectasis in asymptomatic elderly patients. Moreover, Lee et al. demonstrated that air trapping is present in more than 50% of asymptomatic subjects older than 61 years [18].

COPD is a clinically relevant disease, commonly occurring in the elderly and affecting about 10% of adults over the age of 40. COPD is characterized by airway inflammation and subsequent remodeling, with emphysema

**Fig. 8** Axial high-resolution CT shows bronchial wall thickening and mild dilatation in the lower lobes in an asymptomatic 75-year-old female with normal functional pulmonary tests (A). A normal bronchoarterial ratio requires the bronchus and the adjacent pulmonary artery to have the same diameter ( $D$  diameter,  $T$  thickness of the bronchial wall) (B)



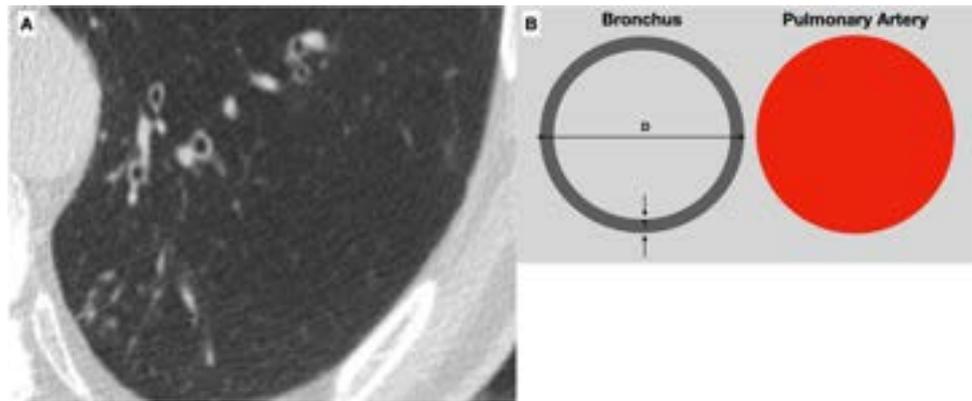

and bronchial alterations being the main pulmonary manifestations. COPD is not limited to the lung and extrapulmonary complications are common, including vascular alterations [15].

Nowadays, spirometry tests alone are not adequate to categorize these heterogeneous group of diseases.

Chest X-ray represents the first imaging modality of choice in patients with known or suspected pulmonary disease. On CXR, indirect signs of pulmonary emphysema may be recognized and are represented by an increase in the radiolucency of the lungs, flattened hemidiaphragms, an increase in the retrosternal airspace (normally < 25 mm), and widening of space ribs (Fig. 9). The only direct sign of emphysema detectable on CXR is the presence of bullae [19]. Extrapulmonary alterations, such as cardiac enlargement, vascular and cardiac valve calcifications, may also be recognized on CXR. Even though CXR is not sensible enough to recognize and properly assess the degree of interstitial involvement and airway alterations, it remains the first step to exclude other causes of lung symptoms.

**Fig. 9** Chest-X-ray in two projections (postero-anterior and latero-lateral) shows a typical example of lung emphysema with pulmonary hyperinflation, flattened hemidiaphragms, and increased lung (A) and retrosternal (B) radiolucency

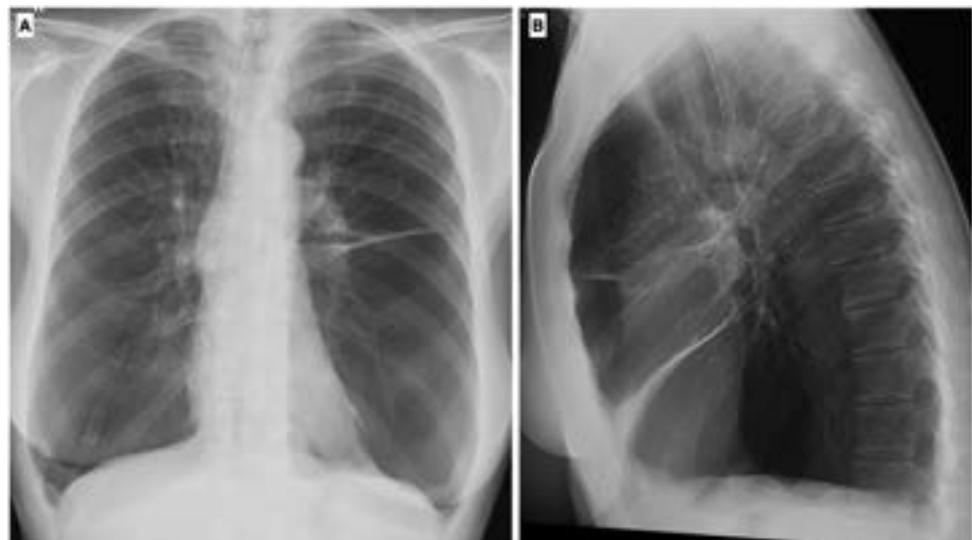

High-resolution CT scan is the gold standard to assess interstitial lung disease. Pulmonary emphysema is the typical smoking-related parenchymal alteration, and, from a pathological point of view, it is defined as the “abnormal permanent enlargement of the airspaces distal to the terminal bronchioles accompanied by destruction of the alveolar wall.” Depending on which part of the acinus is more affected, there are three forms of pulmonary emphysema (centrilobular, paraseptal, and panlobular) that can be easily identified on CT [20] (Fig. 10).

In elderly patients, para-physiological changes as alveolar dilatation in association with a decrease in vascular structures, the so-called “senile lung,” can simulate an early stage of COPD [5].

It has to be considered that patients with similar spirometry tests may suffer from different COPD phenotypes (more emphysematous type or more small airway disease involvement) and these different entities can be recognized and quantified by using CT [21] (Fig. 11).

Moreover, patients suffering from emphysema may benefit from the quantification of the extent of the disease



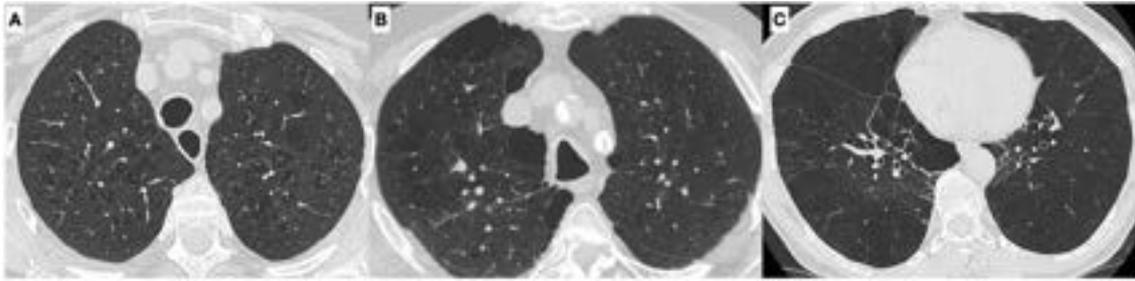

**Fig. 10** Different types of emphysema: centrilobular, in which the central part of the acinus is predominantly affected (A); paraseptal, in which the distal part of the acinus is predominantly involved (B), and panlobular, in which the whole acinus is affected (C)

**Fig. 11** Quantitative analysis of airways and pulmonary emphysema can be done with commercial software, in order to quantify the extent of the disease and to differentiate the contribution of small airways and emphysema in COPD (Courtesy of Lucio Calandriello)



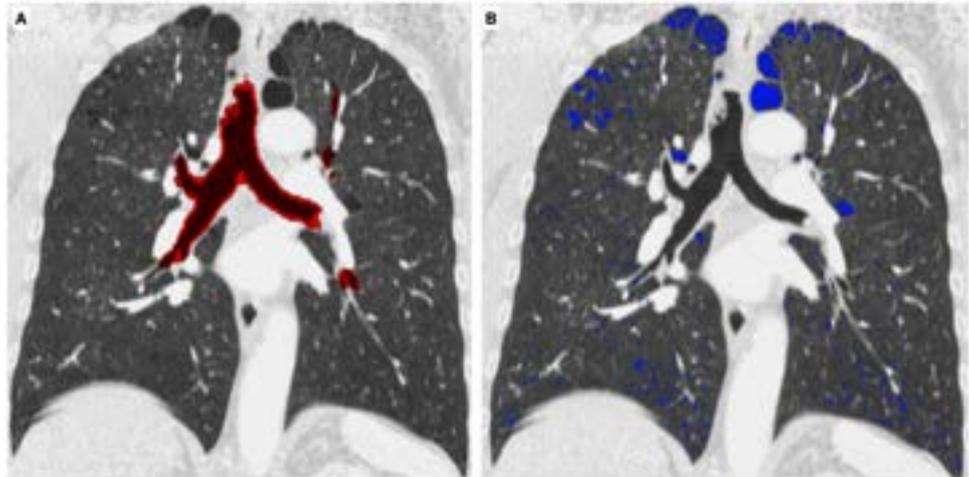

on CT in order to distinguish which ones can benefit from endoscopy treatment or from surgery [22, 23].

### Morphologic Changes of Lung Parenchyma

#### *Interstitial Lung Diseases*

Signs of aging include fibrotic changes, such as linear and reticular opacities, which are common findings in the elderly [14, 24].

Copley et al. demonstrated that a basal subpleural reticular pattern not associated with traction bronchiectasis on CT is frequently seen in asymptomatic elderly patients as a normal aging-related finding, independently of the smoking history. In this context, performing a correct differential diagnosis with clinically relevant interstitial lung diseases or interstitial lung abnormalities (ILA) could be particularly challenging [3, 25].

A focal area of ground glass opacity close to dorsal column osteophytosis is a common imaging finding in elderly patients and it represents an area of dysventilation that should not be confused with a pathological finding (Fig. 12).



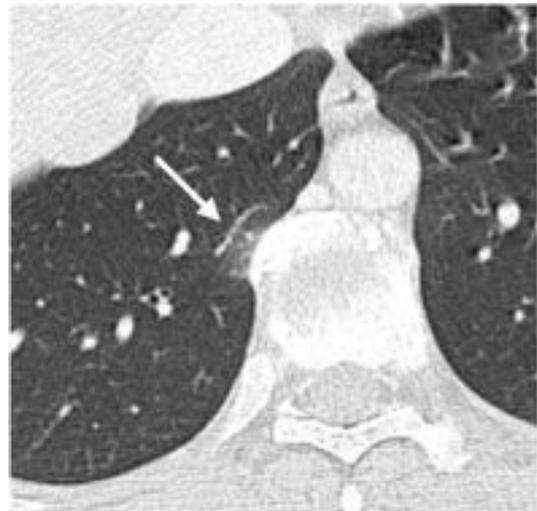

**Fig. 12** Axial CT scan shows a focal ground glass opacity (arrow) close to an osteophyte of the thoracic spine, representing a focal area of atelectasis

Idiopathic pulmonary fibrosis is a condition related to smoking habit and to pulmonary senescence, rare in individuals younger than 65 years [26]. In order to differentiate age-related interstitial changes from the onset of interstitial

**Fig. 13** HRCT demonstrates subpleural basal reticulations in a never-smoker 78-year-old man (arrows) (A). Axial image in a 67-year-old man with a diagnosis of idiopathic pulmonary fibrosis shows diffuse irregular septal thickening, traction bronchiectasis, and honeycombing (B)



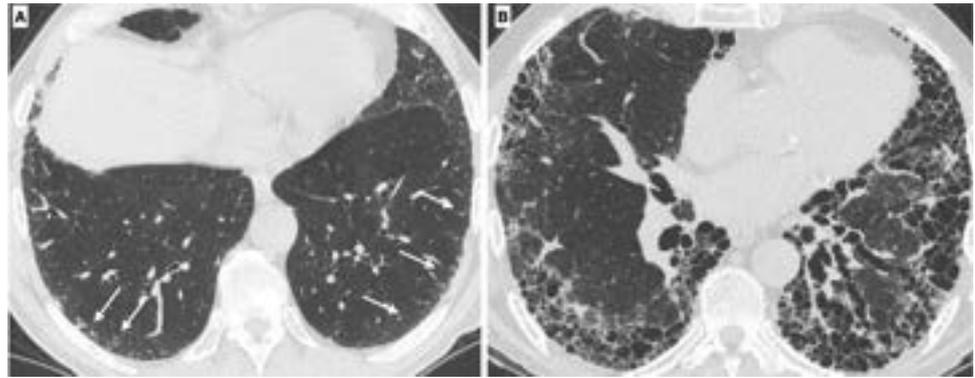

lung disease, it is mandatory to evaluate the extension of the interstitial alterations and the longitudinal behavior of the disease and correlate these findings with clinical features. The presence of honeycombing and extensive traction bronchiectasis are suggestive for fibrotic disease rather than age-related changes (Fig. 13) [••27].

### Lung Nodules

One of the most challenging tasks in thoracic imaging is the detection and characterization of lung nodules, especially on CXR, because of the poor conspicuity of lesions and the overlapping anatomical structures. In the past decades, oblique X-ray projections were usually employed to solve doubtful or equivocal cases, while in recent years DTS has demonstrated to be a useful technique to improve chest lesion diagnosis [28–30] (Fig. 14).

A small solid nodule can be detected on the chest CT of the majority of elderly patients and, due to the increasing numbers of imaging exams, its characterization has become a daily clinical practice problem [5]. There are some specific radiological findings which indicate the probable benign nature of a nodule, such as fat components or popcorn calcifications. However, the majority of incidentally detected lung nodules on CT scan remain of uncertain nature and need a follow-up CT, according to the Fleischner recommendations for the managing of lung nodules [31]. It is interesting that these guidelines require the quantification of the nodule's diameter, but also of its volume to classify the risk of malignancy. In addition, considering that a doubling time of more than 500 days for solid nodules has a 98% negative predictive value of malignancy, it is mandatory for radiologists to calculate, as precisely as possible, the volume of the lung nodule [32]. Nevertheless, the limits of manual measurements are well known. In this scenario, artificial intelligence systems, and in particular computer-aided diagnosis (CAD), could be helpful for detection (CADe) and characterization (CADx) of lung nodules on both CXR and CT scan [•33]. A large number of different commercial software can be used to

calculate volume and doubling time of nodules to evaluate the probability of malignant growth (Fig. 15).

In specific cases, lung biopsy or surgery need to be performed to characterize the nature of a lung nodule; however, elderly patients are at higher risk to develop both minor and major complications when undergoing this kind of procedures. Thus, it emerges the need for non-invasive systems to estimate the pre-test probability of malignancy. A recent application of AI systems in characterizing lung nodules is represented by radiomics, a procedure that quantitatively analyzes imaging features to provide information regarding the nature of the nodule, but also to predict the mutational profile of the tumor and to assess the response to therapy or the tumor aggressiveness [34].

### Pleural Diseases

#### Pleural Effusion

Pleural effusion is widely more frequent in elderly patients, since pathological conditions causing an imbalance between fluid production and absorption, like cardiopulmonary disorders, malignant tumors, cirrhosis, inflammatory diseases, or pulmonary fibrosis, strongly develop from older age.

On CXR in standing position, pleural effusion manifests with blunting of the costophrenic and/or the cardiophrenic angle, sometimes with a meniscus and with contralateral mediastinal shift when large amount of fluid is present. However, on account of the fragility of elderly patients, CXR is frequently performed in supine position and pleural effusion may manifests with a reduction of parenchymal transparency only. Therefore, in the supine antero-posterior view, when increased opacity of a hemithorax without obscuration of vascular markings is seen, pleural effusion should be suspected. In addition, adhesions between visceral and parietal pleura in elderly patients can lead to loculated effusion that can simulate a mass [35, 36].

CT is more sensible than x-ray to identify pleural effusion, even with low amount of fluid. CT is useful in

**Fig. 14** Chest X-ray shows a doubtful nodule in the right lung (arrow). DTS demonstrates that this opacity is due to a bony island of sclerosis in the costal arch (enostosis) (B). Enostosis is a typical imaging finding which can mimic a pulmonary opacity in the elderly



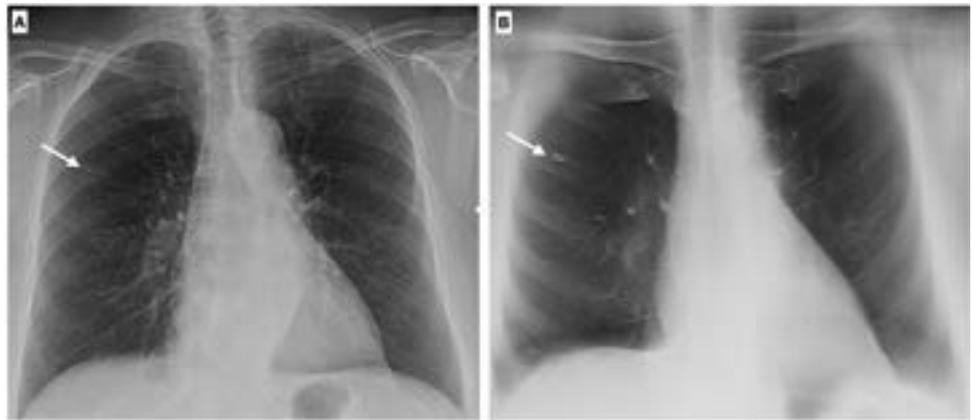

**Fig. 15** A baseline CT scan shows an incidental lung nodule in the right apex (A); 13 months later a follow-up CT scan was performed (B). By applying a CAD system, the diameter, the volume, and the doubling time can be calculated



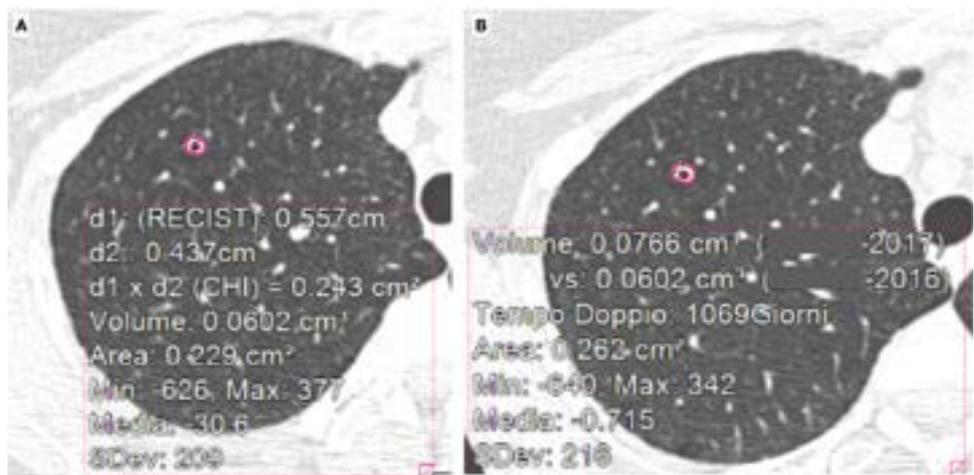

recognizing acute hemorrhage, based on its HU values and on the presence of fluid–fluid levels, in differentiating between pleural effusion and empyema and in identifying the underlying causes of pleural effusion (like malignant tumors). Malignant effusions are usually greater than 500 mL and they often represent the first evidence of malignancy. For lung, breast, and ovarian metastases, 92% of pleural effusions are ipsilateral to the primary lesion. These lesions spread via hematogenous dissemination, by pleural invasion (as in T3 bronchogenic cancers), or by direct pleural seeding [35, 37].

#### *Pleural Plaques*

Pleural plaques are the main and most frequent benign pleural pathology consequent to asbestos exposure, definitely more frequent in elderly subjects, as long as that they manifest after 15–20 years at least from initial exposure. They are 1–10 mm thick (thicker when developing adjacent to ribs) and predominantly develop in the chest wall, usually in the anterior upper region, or in the diaphragmatic

pleura (sparing the costophrenic recesses), while the mediastinal region is rarely affected [35] (Fig. 16).

On CXR, pleural plaques present as focal pleural thickening with a well-defined inner margin, usually bilateral and asymmetrical. Typically, they involve posterolateral regions, along the costal margins and the diaphragm. They are frequently calcified, with punctate, linear, or “cake-like” calcifications. The main differential diagnoses are rib fractures, extra-pleural fat, and pleural tumors, mainly mesothelioma. On CXR, mesothelioma presents with pleural plaques, volume loss of the hemithorax involved, ipsilateral shift of the mediastinum, lymphadenopathy, and pleural effusion [35].

CT allows a better detection and location of pleural plaques, whether they are calcified or not. CT permits to differentiate between pleural plaques and subpleural fat deposits (typically bilateral and symmetrical), between benign pleural plaques and mesothelioma, presenting on CT as a soft tissue attenuation pleural mass or nodulation that penetrates the interlobar fissures and completely encases the lung in advanced stages. CT identifies also



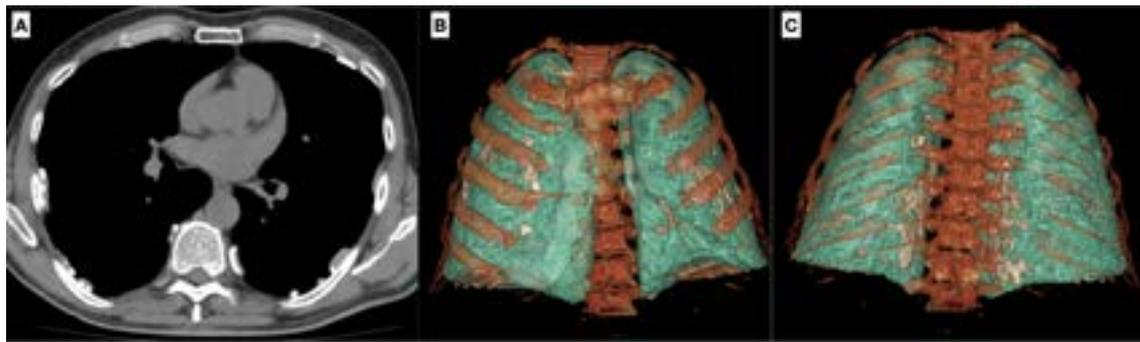

**Fig. 16** Axial CT image shows bilateral pleural plaques in a 76-year-old male with previous asbestos exposure (A). Three-dimensional reconstructions show the typical distribution of the pleural plaques (B, C)



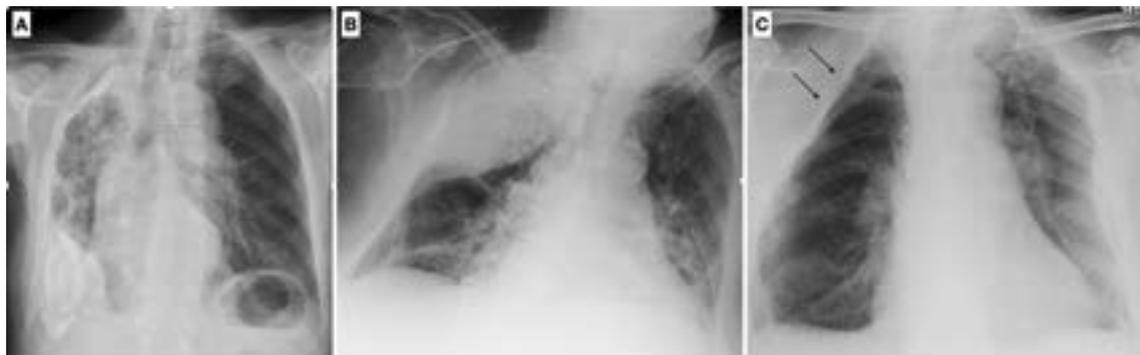

**Fig. 17** Chest X-ray shows diffuse calcified pleural plaques on the right hemithorax due to the presence of extensive and coarse unilateral calcified pleural thickening (fibrothorax) (A). Chest X-ray shows an extensive opacity of the right upper lung with smooth

internal margins and an obtuse angle with the lateral chest wall due to the sequelae of an extra-pleural artificial pneumothorax (B). Chest X-ray of an 83-year-old female shows multiple ribs resection following surgical treatment of TB (thoracoplasty) (C)

mesothelioma spread within the pleura and the local invasion of the chest wall, of the diaphragm and of the lymph nodes [35, 37].

#### *Late Sequelae of Tuberculosis*

Nowadays, tuberculosis (TB) is still a worrying cause of death worldwide and it represents a pathology of special interest in the geriatric population; indeed, the elderly are at higher risk for pulmonary infections, for reactivation of a latent TB (tuberculosis) and for acquisition of a new TB infection [38].

The availability of antibiotics, after the Second World War, has dramatically changed the treatment and prognosis of patients suffering of TB. Therefore, late sequelae of an old TB infection or surgical TB treatment, the last no more in use, are typically seen in the elderly and are represented by fibrothorax, extra-pleural artificial pneumothorax, and thoracoplasty.

*Fibrothorax* is defined as fibrosis within the pleural space, occurring after the inflammatory response to a series

of pathological conditions, as tuberculosis, thoracic empyema, asbestos-related pleural disease, rheumatoid arthritis, and hemothorax. Fibrothorax is characterized by pleural thickening, which may be calcified, and volume loss of the affected hemithorax (Fig. 17A). The mediastinal pleura is usually spared [39].

*Extrapleural artificial pneumothorax* was a procedure for the treatment of TB, consisting in the introduction of air into the pleural cavity or between the coverings of the lung, that lead to the collapse of the diseased area and to a complete recovery (Fig. 17B). This procedure was first performed by Tuffier in 1891. Before the use of air to fill the created space, many different substances were used, including paraffin packs; however, these substances could erode the pulmonary tissue, or the chest wall and skin, making this procedure, at least, not a very satisfactory form of treatment [40].

This method is not used anymore since 1960 in Italy.

*Thoracoplasty* is a surgical procedure that was originally designed to permanently collapse the cavities of pulmonary tuberculosis. It consists in the surgical removal of rib bones

from the chest wall (generally 2–3 ribs), resection of the parietal pleura, periosteum, and intercostal muscles (Fig. 17C).

Until supplanted by effective chemotherapy, it was one of several methods used to put the lung to rest, in order to inactivate the disease (41).

## Conclusions

Diagnostic imaging has an important role in recognizing para-physiological changes of the respiratory system and to differentiate them from pathological conditions.

In an increasingly older population, Radiologists have to become familiar with chest imaging findings physiologically related to aging, in order to reduce misinterpretations.

## Declarations

**Conflict of interest** For all authors none were declared.

**Ethical Approval** This article does not contain any studies with human or animal subjects performed by any of the authors.

## References

Recently published papers of particular interest have been highlighted as:

- Of importance
- Of major importance

1. World Population Prospects 2022, Summary of Results. [https://www.un.org/development/desa/pd/sites/www.un.org/development/desa/pd/files/wpp2022\\_summary\\_of\\_results.pdf](https://www.un.org/development/desa/pd/sites/www.un.org/development/desa/pd/files/wpp2022_summary_of_results.pdf).
2. Singh S, Bajorek B. Defining “elderly” in clinical practice guidelines for pharmacotherapy. *Pharm Pract (Granada)*. 2014;12(4):489.
3. Copley SJ, Wells AU, Hawtin KE, Gibson DJ, Hodson JM, Jacques AE, et al. Lung morphology in the elderly: comparative CT study of subjects over 75 years old versus those under 55 years old. *Radiology*. 2009;251(2):566–73.
4. Hochegger B, Meirelles GS, Irion K, Zanetti G, Garcia E, Moreira J, et al. The chest and aging: radiological findings. *J Bras Pneumol*. 2012;38(5):656–65.
5. Gossner J, Nau R. Geriatric chest imaging: when and how to image the elderly lung, age-related changes, and common pathologies. *Radiol Res Pract*. 2013;2013: 584793.
6. Lassandro F, Iasiello F, Pizza NL, Valente T, Stefano ML, Grassi R, et al. Abdominal hernias: radiological features. *World J Gastrointest Endosc*. 2011;3(6):110–7.
7. Klitgaard H, Mantoni M, Schiaffino S, Ausoni S, Gorza L, Laurent-Winter C, et al. Function, morphology and protein expression of ageing skeletal muscle: a cross-sectional study of elderly men with different training backgrounds. *Acta Physiol Scand*. 1990;140(1):41–54.
8. ••Benz E, Trajanoska K, Lahousse L, Schoufour JD, Terzikhan N, De Roos E, et al. Sarcopenia in COPD: a systematic review

- and meta-analysis. *Eur Respir Rev*. 2019;28(154). *This systematic review highlights the prevalence of sarcopenia in COPD patients.*
9. Lahousse L, Ziere G, Verlinden VJ, Zillikens MC, Uitterlinden AG, Rivadeneira F, et al. Risk of frailty in elderly with COPD: a population-based study. *J Gerontol A Biol Sci Med Sci*. 2016;71(5):689–95.
10. VazFragoso CA, Enright PL, McAvay G, Van Ness PH, Gill TM. Frailty and respiratory impairment in older persons. *Am J Med*. 2012;125(1):79–86.
11. Francisco MJN, Rahal AJ, Vieira FA, Silva PS, Funari MB. Advances in lung ultrasound. *Einstein (Sao Paulo)*. 2016;14(3):443–8.
12. Bryl B, Merrix S, Proud D, Marin A, Byrne A, Duckers J. Are we missing the opportunity to measure muscle mass on computed tomography thorax? *J Thorac Imaging*. 2021;36(2):W32–3.
13. Lee K, Shin Y, Huh J, Sung YS, Lee IS, Yoon KH, et al. Recent issues on body composition imaging for sarcopenia evaluation. *Korean J Radiol*. 2019;20(2):205–17.
14. Occhipinti M, Larici AR, Bonomo L, Incalzi RA. Aging airways: between normal and disease. A multidimensional diagnostic approach by combining clinical, functional, and imaging data. *Aging Dis*. 2017;8(4):471–85.
15. Washko GR. The role and potential of imaging in COPD. *Med Clin N Am*. 2012;96(4):729–43.
16. Hasegawa M, Nasuhara Y, Onodera Y, Makita H, Nagai K, Fuke S, et al. Airflow limitation and airway dimensions in chronic obstructive pulmonary disease. *Am J Respir Crit Care Med*. 2006;173(12):1309–15.
17. Matsuoka S, Uchiyama K, Shima H, Ueno N, Oish S, Nojiri Y. Bronchoarterial ratio and bronchial wall thickness on high-resolution CT in asymptomatic subjects: correlation with age and smoking. *AJR Am J Roentgenol*. 2003;180(2):513–8.
18. Lee KW, Chung SY, Yang I, Lee Y, Ko EY, Park MJ. Correlation of aging and smoking with air trapping at thin-section CT of the lung in asymptomatic subjects. *Radiology*. 2000;214(3):831–6.
19. Müller NL, Coxson H. Chronic obstructive pulmonary disease. 4: imaging the lungs in patients with chronic obstructive pulmonary disease. *Thorax*. 2002;57(11):982–5.
20. Hansell DM, Bankier AA, MacMahon H, McLoud TC, Müller NL, Remy J. Fleischner Society: glossary of terms for thoracic imaging. *Radiology*. 2008;246(3):697–722.
21. Hackx M, Bankier AA, Gevenois PA. Chronic obstructive pulmonary disease: CT quantification of airways disease. *Radiology*. 2012;265(1):34–48.
22. Fischer AM, Yacoub B, Savage RH, Martinez JD, Wichmann JL, Sahbae P, et al. Machine learning/deep neuronal network: routine application in chest computed tomography and workflow considerations. *J Thorac Imaging*. 2020;35(Suppl 1):S21–7.
23. Remy-Jardin M, Faivre JB, Kaergel R, Hutt A, Felloni P, Khung S, et al. Machine learning and deep neural network applications in the thorax: pulmonary embolism, chronic thromboembolic pulmonary hypertension, aorta, and chronic obstructive pulmonary disease. *J Thorac Imaging*. 2020;35(Suppl 1):S40–8.
24. Ciccamese F, Chiesa AM, Feletti F, Vizioli L, Pasquali M, Forti P, et al. The senile lung as a possible source of pitfalls on chest ultrasonography and computed tomography. *Respiration*. 2015;90(1):56–62.
25. Chae KJ, Jin GY, Goo JM, Chung MJ. Interstitial lung abnormalities: what radiologists should know. *Korean J Radiol*. 2021;22(3):454–63.
26. Raghu G, Remy-Jardin M, Myers JL, Richeldi L, Ryerson CJ, Lederer DJ, et al. Diagnosis of idiopathic pulmonary fibrosis. An official ATS/ERS/JRS/ALAT clinical practice guideline. *Am J Respir Crit Care Med*. 2018;198(5):e44–68.
27. ••Ledda RE, Milanese G, Milone F, Leo L, Balbi M, Silva M, et al. Interstitial lung abnormalities: new insights between theory

- and clinical practice. *Insights Imaging*. 2022;13(1):6. *This reference highlights the importance of ILA recognition and discuss the most recent advancement in understanding this radiological entity.*
28. Quaia E, Baratella E, Cernic S, Lorusso A, Casagrande F, Cioffi V, et al. Analysis of the impact of digital tomosynthesis on the radiological investigation of patients with suspected pulmonary lesions on chest radiography. *Eur Radiol*. 2012;22(9):1912–22.
  29. Quaia E, Baratella E, Poillucci G, Kus S, Cioffi V, Cova MA. Digital tomosynthesis as a problem-solving imaging technique to confirm or exclude potential thoracic lesions based on chest X-ray radiography. *Acad Radiol*. 2013;20(5):546–53.
  30. Quaia E, Baratella E, Poillucci G, Gennari AG, Cova MA. Diagnostic impact of digital tomosynthesis in oncologic patients with suspected pulmonary lesions on chest radiography. *Eur Radiol*. 2016;26(8):2837–44.
  31. Bueno J, Landeras L, Chung JH. Updated Fleischner Society guidelines for managing incidental pulmonary nodules: common questions and challenging scenarios. *Radiographics*. 2018;38(5):1337–50.
  32. Revel MP, Merlin A, Peyrard S, Triki R, Couchon S, Chatellier G, et al. Software volumetric evaluation of doubling times for differentiating benign versus malignant pulmonary nodules. *AJR Am J Roentgenol*. 2006;187(1):135–42.
  33. •Chassagnon G, Vakalopoulou M, Paragios N, Revel MP. Artificial intelligence applications for thoracic imaging. *Eur J Radiol*. 2020;123:108774. *This reference is focused on the use of Artificial Intelligence in thoracic imaging.*
  34. Coroller TP, Agrawal V, Huynh E, Narayan V, Lee SW, Mak RH, et al. Radiomic-based pathological response prediction from primary tumors and lymph nodes in NSCLC. *J Thorac Oncol*. 2017;12(3):467–76.
  35. Webb WR, Higgins CB. *Thoracic imaging: pulmonary and cardiovascular radiology*. Philadelphia: Lippincott Williams & Wilkins; 2016.
  36. Goodman LR. *Felson's principles of chest roentgenology, a programmed text*. 5th ed. Amsterdam: Elsevier; 2019.
  37. Dal Pozzo G. *Compendio di Tomografia Computerizzata e TC multistrato*. Corpo intero: UTET scienze mediche; 2009.
  38. Caraux-Paz P, Diamantis S, de Wazières B, Gallien S. Tuberculosis in the elderly. *J Clin Med*. 2021;10(24):5888.
  39. Choi JA, Hong KT, Oh YW, Chung MH, Seol HY, Kang EY. CT manifestations of late sequelae in patients with tuberculous pleuritis. *AJR Am J Roentgenol*. 2001;176(2):441–5.
  40. Mondoni M, Centanni S, Sotgiu G. New perspectives on difficult-to-treat tuberculosis based on old therapeutic approaches. *Int J Infect Dis*. 2020;92S:S91–9.
  41. Krasnov D, Krasnov V, Skvortsov D, Felker I. Thoracoplasty for tuberculosis in the twenty-first century. *Thorac Surg Clin*. 2017;27(2):99–111.

**Publisher's Note** Springer Nature remains neutral with regard to jurisdictional claims in published maps and institutional affiliations.

Springer Nature or its licensor (e.g. a society or other partner) holds exclusive rights to this article under a publishing agreement with the author(s) or other rightsholder(s); author self-archiving of the accepted manuscript version of this article is solely governed by the terms of such publishing agreement and applicable law.

# QUESTIONNAIRE

## A6(25) Part 1 of 2

### Aging-Related Findings of the Respiratory System in Chest Imaging: Pearls and Pitfalls

#### INSTRUCTIONS

- Read through the article and answer the multiple-choice questions provided below.
- Some questions may have more than one correct answer; in which case you must mark all the correct answers.

#### Main Text

**Question 1:** What is one of the common morphological changes in the chest wall of elderly patients?

- A:** Decreased sagittal diameter
- B:** Reduction in the lateral diameter
- C:** Elevation of the left hemidiaphragm
- D:** Increase in muscle mass

**Question 2:** An elevated right hemidiaphragm in the elderly is associated with .....

- A:** Heart disease
- B:** Lung cancer
- C:** The anatomical relationship between the lung and liver
- D:** A hiatal hernia

**Question 3:** Large hiatal hernia occurs more frequently in older age, particularly in \_\_\_\_\_, due to the weakened or torn phrenoesophageal membrane.

- A:** Males
- B:** Females

**Question 4:** What musculoskeletal condition is strongly linked with chronic obstructive pulmonary disease (COPD) in elderly patients?

- A:** Osteoporosis
- B:** Sarcopenia
- C:** Osteoarthritis
- D:** Muscle atrophy

**Question 5:** What imaging method is primarily used to measure paraspinal and pectoral muscle in the elderly?

- A:** Ultrasound
- B:** Chest X-ray
- C:** MRI
- D:** Chest CT

#### Morphological Changes of the Airways

**Question 6:** What finding is commonly seen in about 40%-65% of people aged 60-79 years in the tracheobronchial area?

- A:** Bronchial wall thickening
- B:** Saber-sheath trachea
- C:** Tracheobronchial cartilage calcifications
- D:** Air trapping

**Question 7:** What is considered a pathognomonic sign of chronic obstructive pulmonary disease (COPD)?

- A:** Decrease in muscle mass
- B:** Bronchiectasis
- C:** Saber-sheath trachea
- D:** Air trapping

**Question 8:** What condition is associated with bronchial wall thickening and mild dilatation in asymptomatic elderly patients?

- A:** Pulmonary fibrosis
- B:** Tuberculosis
- C:** COPD
- D:** Bronchiectasis

**Question 9:** Even if Matsuoka et al. reported a significant relationship between bronchoarterial ratio and aging, it is still not clear how to interpret these radiological findings; therefore, particular attention should be paid in diagnosing bronchiectasis in asymptomatic elderly patients.

Is this statement **TRUE** or **FALSE**?

- A:** TRUE
- B:** FALSE

**Question 10:** What percentage of adults over the age of 40 is affected by COPD?

- A:** 5%
- B:** 10%
- C:** 15%
- D:** 20%

**Question 11:** Which imaging modality is considered the first step in evaluating patients with known or suspected pulmonary disease?

- A: MRI
- B: Ultrasound
- C: Chest X-ray
- D: CT scan

**Question 12:** Which of the following statements is **TRUE** regarding chest X-rays (CXR) in the assessment of lung symptoms?

- A: CXR is highly sensitive and can accurately assess the degree of interstitial involvement and airway alterations
- B: CXR is the first step to exclude other causes of lung symptoms
- C: CXR is only used for diagnosing lung cancer and is not useful for other lung conditions
- D: CXR is the most advanced imaging technique available for evaluating lung symptoms

**Question 13:** On CXR, indirect signs of pulmonary emphysema may be recognized and are represented by .....

- A: An increase in the radiolucency of the lungs
- B: Flattened hemidiaphragms
- C: An increase in the retrosternal airspace (normally\25 mm)
- D: Widening of space ribs
- E: The presence of bullae

**Question 14:** Which of the following statements is **TRUE** regarding the assessment of interstitial lung disease?

- A: A standard chest X-ray is the gold standard
- B: High-resolution CT scan is the gold standard
- C: MRI is the most effective imaging technique
- D: Ultrasound is the preferred method

### **Morphologic Changes of Lung Parenchyma**

#### Interstitial lung diseases

**Question 15:** What radiological pattern is often seen in asymptomatic elderly patients but is not necessarily pathological?

- A: Honeycombing
- B: Basal subpleural reticular pattern
- C: Focal area of ground-glass opacity
- D: Bullae

**THE END**

# QUESTIONNAIRE

## A6(25) Part 2 of 2

### Agging-Related Findings of the Respiratory System in Chest Imaging: Pearls and Pitfalls

#### INSTRUCTIONS

- Read through the article and answer the multiple-choice questions provided below.
- Some questions may have more than one correct answer; in which case you must mark all the correct answers.

**Question 1:** Is it **TRUE** that the presence of honeycombing and extensive traction bronchiectasis are suggestive for fibrotic disease rather than age-related changes?

- A:** YES
- B:** NO

**Question 2:** What imaging finding can simulate atelectasis in elderly patients?

- A:** Pleural effusion
- B:** Ground-glass opacity
- C:** Air trapping
- D:** Reticulonodular pattern

**Question 3:** What feature on CT suggests fibrotic disease rather than age-related changes?

- A:** Reticulations
- B:** Bronchiectasis without fibrosis
- C:** Honeycombing
- D:** Ground-glass opacity

#### Lung nodules

**Question 4:** Which of the following statements are **TRUE**?

- A:** One of the most challenging tasks in thoracic imaging is the detection and characterization of lung nodules, especially on CXR
- B:** A small solid nodule can be detected on the chest CT of the majority of elderly patients and, due to the increasing numbers of imaging exams, its characterization has become a daily clinical practice problem
- C:** There are some specific radiological findings which indicate the probable malignant nature of a nodule, such as fat components or popcorn calcifications
- D:** Considering that a doubling time of more than 500 days for solid nodules has a 98% negative predictive value of malignancy, it is mandatory for radiologists to calculate, as precisely as possible, the volume of the lung nodule

#### Pleural effusion

**Question 5:** Therefore, in the supine antero-posterior view, when increased opacity of a hemithorax without obscuration of vascular markings is seen, pleural effusion should be suspected. Is this statement **TRUE** or **FALSE**?

- A:** TRUE
- B:** FALSE

#### Pleural plaques

**Question 6:** What type of pleural pathology is commonly seen after asbestos exposure in elderly patients?

- A:** Pleural effusion
- B:** Pleural plaques
- C:** Pneumothorax
- D:** Pleural thickening

**Question 7:** What is the most reliable imaging method to detect and locate pleural plaques, whether they are calcified or not?

- A:** Chest X-ray
- B:** Ultrasound
- C:** CT scan
- D:** MRI

#### Late sequelae of tuberculosis

**Question 8:** What is a common sequela of tuberculosis seen in elderly patients?

- A:** Pulmonary embolism
- B:** Fibrothorax
- C:** Bronchiectasis
- D:** Emphysema

**Question 9:** What historical treatment for tuberculosis involved the surgical removal of rib bones?

- A:** Thoracoplasty
- B:** Extrapleural pneumothorax
- C:** Fibrothorax
- D:** Pleurodesis

## Conclusions

### Question 10: TRUE or FALSE:

"Diagnostic imaging is essential for recognizing para-physiological changes in the respiratory system and differentiating them from pathological conditions, especially in an increasingly older population."

**A:** TRUE

**B:** FALSE

**THE END**



**FOCUS ON HEALTH**

[www.foh-cpd.co.za](http://www.foh-cpd.co.za)

Cell: 074 230 3874

Tel: 012 653 0133 / 2373 / 2394

Mon-Fri: 08:00-16:00

400 Theuns van Niekerk Street

Wierda Park

0157

PO Box 71

Wierda Park

0149

**MEMBER INFO**

(Complete sections marked with an asterisk \*)

**\*FOH number**

**\*HPCSA number**

**ID number**

**Personal detail changes**

**I hereby declare that the completion of this document is my own effort without any assistance.**

SIGNED:

DATE:

This activity is accredited for **FOUR (4) CLINICAL CEU'S**. You have to achieve **70%** to pass this activity.

**ANSWER SHEET**

**A6(25)**

Aging-Related Findings of the Respiratory System in Chest Imaging: Pearls and Pitfalls

*Time spent on activity											hour											min										
PART 1											PART 2																					
	A	B	C	D	E		A	B	C	D	E		A	B	C	D	E		A	B	C	D	E									
1						9						1						6														
2						10						2						7														
3						11						3						8														
4						12						4						9														
5						13						5						10														
6						14																										
7						15																										
8																																

How relevant was the content of this activity to your scope of practice?			
Not at all	Somewhat	Mostly	Extremely

**RETURN ANSWER SHEET TO**

Online members, complete your answer sheet online

CPD PORTAL: <http://foh-cpd.co.za/cpd-online/cpd-user> (Username: FOH number & Password: ID)

(Results are available immediately)

Email or hard copy members, complete your answer sheet online or return it to:

WHATSAPP: 074 230 3874 EMAIL: info@foh-cpd.co.za

(Results will be sent via email)

You will receive a confirmation of receipt SMS within 12-24hours, if not received please send again.

Have a suggestion or comment?

Send it to us on EMAIL or WHATSAPP